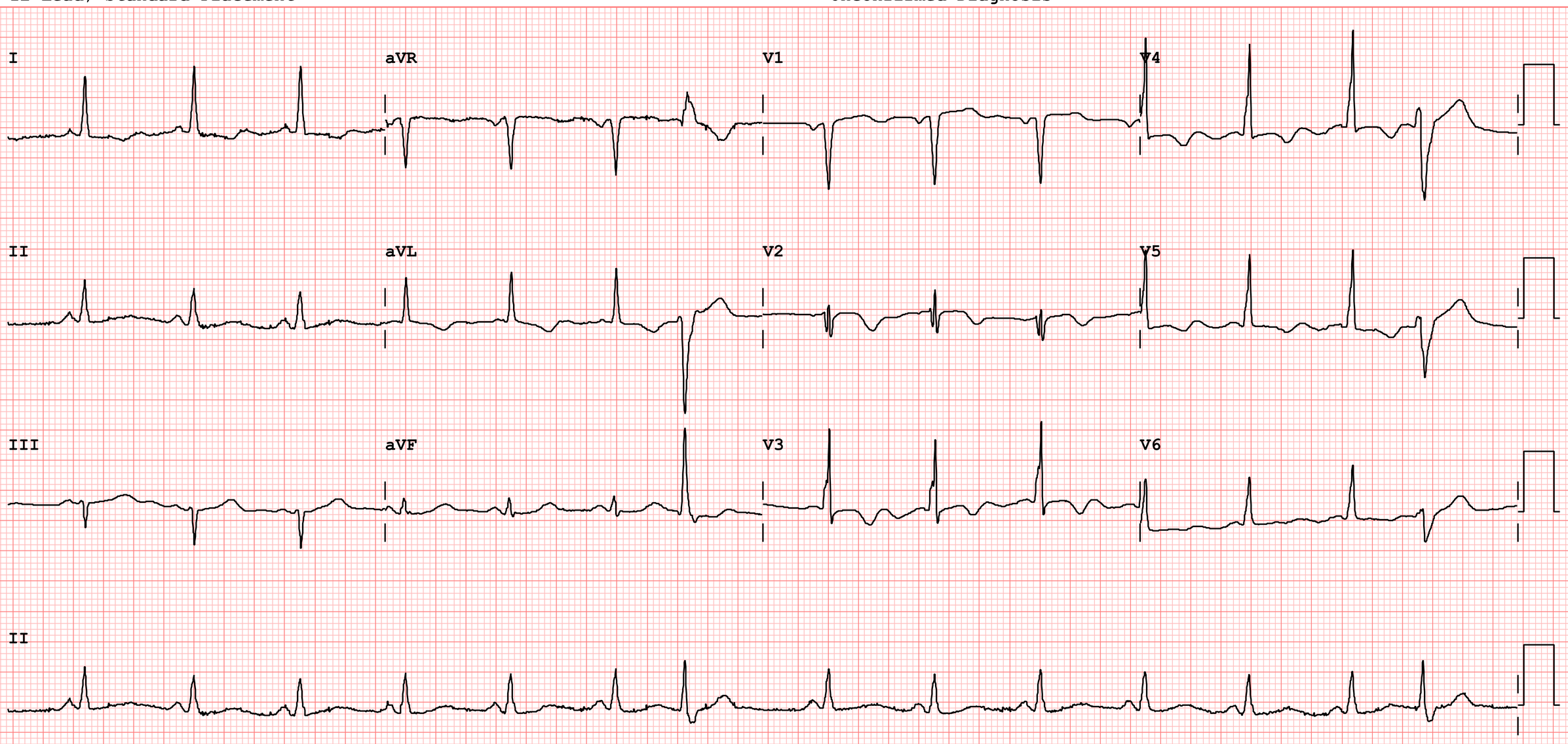
MANDA DURGAIAH 17/08/2022 14:00:46

78 Years Male SRINIVASA HEART CENTRE,HNK,WGL.

Rate	86	. SINUS RHYTHM.....normal P axis, V-rate 50- 99
RR	698	. MULTIPLE VENTRICULAR PREMATURE COMPLEXES.....V complexes w/ short R-R intervls
PR	124	. PROBABLE LEFT ATRIAL ENLARGEMENT.....P >50mS, <-0.10mV V1
QRSD	82	. ABNORMAL T, CONSIDER ISCHEMIA, LATERAL LEADS.....T <-0.20mV, I aVL V5 V6
QT	378	. BASELINE WANDER IN LEAD(S) V2,V3,V4,V5,V6
QTcB	452	
QTcF	426	
--AXIS--		
P	51	
QRS	11	
T	118	

- ABNORMAL ECG -

12 Lead; Standard Placement Unconfirmed Diagnosis



Device: Speed: 25 mm/sec Limb: 10 mm/mV Chest: 10.0 mm/mV F 60~ 0.15-150 Hz 100B CL P?